$\langle Case Report \rangle$

A case of synchronous triple cancer of the esophagus, stomach, and colon detected by using gastrointestinal screening endoscopy

Takahisa MURAO¹⁾, Tomoari KAMADA²⁾, Aya SUNAGO²⁾ Ryo KATSUMATA³⁾, Mitsuhiko SUEHIRO³⁾, Noriaki MANABE⁴⁾ Tomoki YAMATSUJI⁵⁾, Yasumasa MONOBE⁶⁾, Hiroshi NAGAI⁷⁾ Toshihiro TAKAO²⁾, Akiko SHIOTANI¹⁾, Ken HARUMA³⁾

1) Division of Gastroenterology, Department of Internal Medicine,

2) Department of Health Care Medicine,

3) Department of General Internal Medicine 2,

4) Department of Endoscopy and Ultrasound,

5) Department of General Surgery,

6) Department of Pathology, Kawasaki Medical School

7) Nagai Medical Clinic

ABSTRACT In recent years, the detected number of multiple primary malignant tumors (MPMTs) in the gastrointestinal tract has been increasing with the advancement of gastrointestinal endoscopic equipment and the spread of endoscopic screening.

Here, we report a case of synchronous MPMTs of the esophagus, stomach, and colon detected by means of gastrointestinal screening endoscopy. The patient was a 67-year-old man who regularly visited the medical clinic for hypertension. He had a history of alcohol consumption (sake index: 250, with alcohol flushing syndrome) and smoking (Brinkman index: 800), and a family history of cancer (his father had gastric cancer).

At the medical clinic, he underwent gastrointestinal endoscopy for screening purposes. Prior observation with linked-color imaging (LCI), a type of image-enhanced endoscopy (IEE), revealed an irregular depressed lesion in the mid-esophagus. Simultaneously, an irregular, highly deformed depressed lesion and a small depressed lesion were detected on the incisura of the lesser curvature and the lesser curvature of the antrum, respectively. The esophageal lesion was identified as squamous cell carcinoma and both gastric lesions were identified as well-differentiated adenocarcinoma.

The patient was referred to our hospital for further examination and treatment for esophageal and gastric cancer. Subsequent colonoscopy revealed a well-defined, ulcerative tumor in the

Tomoari Kamada

Phone : 81 86 225 2111 Fax : 81 86 232 8343 E-mail: tkamada@med.kawasaki-m.ac.jp

Corresponding author

Department of Health Care Medicine, Kawasaki Medical School, Kawasaki Medical School General Medical Center, 2-6-1 Nakasange, Kita-Ku, Okayama, 700-8505, Japan

transverse colon. First, endoscopic submucosal dissection was performed for the esophageal lesion, followed by laparoscopy-assisted distal gastrectomy with D1+ lymph-node dissection and transverse colectomy with D2 lymph-node dissection for the gastric and colorectal lesions, respectively. Histopathologically, the main gastric and colonic tumors were in advanced stages; fortunately, the esophageal cancer was an early-stage lesion (7×5 mm, 0-IIc, pT1a-LPM, INFa, ly0, v0, pCurA), which has a much better prognosis than advanced esophageal cancer.

In patients with multiple cancer risk factors (alcohol consumption, smoking, and family history), it is important to consider the possibility of MPMTs. Furthermore, upper gastrointestinal observation combined with IEE, such as LCI, may be useful in the early detection of lesions.

doi:10.11482/KMJ-E202248009 (Accepted on March 19, 2022)

Key words : Esophageal cancer, Image-enhanced endoscopy, Gastrointestinal screening endoscopy,

Linked color imaging, Synchronous triple cancers

INTRODUCTION

With the development of tumor diagnostic technology, the incidence of multiple primary malignant tumors (MPMTs) has increased greatly $^{1-3)}$. There are two types of MPMTs: synchronous and metachronous. The former may be defined as a second primary malignancy diagnosed within 6 months of the diagnosis of the first primary malignancy, while the latter refers to a second primary malignancy diagnosed more than 6 months after the first primary malignancy²⁾.

Narrow-band optical methods used in imageenhanced endoscopy (IEE) include narrow-band imaging (NBI), blue-laser imaging (BLI), and linked-color imaging (LCI), all of which make use of irradiated light of a specific wavelength. Recently, IEE was reported as being more effective than white-light imaging (WLI) for the early detection of upper gastrointestinal tumors⁴⁻¹¹⁾.

Here, we report a case of triple cancer in which early-stage esophageal cancer was treated with endoscopic submucosal dissection (ESD) and simultaneous multiple gastric cancers and colon cancer were treated surgically.

CASE REPORT

[Patient] A 67-year-old man. [Chief complaint] None. [Past illness] None.

[Family history] Gastric cancer (the patient's father).

[History of alcohol consumption] Sake index: 250, alcohol flushing syndrome.

[Smoking history] Brinkman index: 800.

[Medical history] Treated for hypertension with a single medication to date at a medical clinic.

[Present illness] In November 2020 the patient underwent gastrointestinal endoscopy for the first time at a local medical clinic, upon which one lesion was observed in the esophagus and two in the stomach. That in the esophagus was diagnosed as squamous cell carcinoma (SCC) and those in the stomach were both diagnosed as welldifferentiated adenocarcinoma. In January of the following year, he was referred to our hospital for further investigation and treatment. He underwent a colonoscopy at our hospital for preoperative screening purposes.

[Physical findings] Height: 163 cm, weight: 53.5 kg (BMI: 20.1 kg/m^2). No anemia was detected upon investigation of the palpebral conjunctiva, there was no abnormality in the chest, and the abdomen was flat and soft.

[Blood examination at the first visit to our hospital] Table 1 summarizes the hematological and biochemical findings at the initial

Table 1. Hematological and biochemical findings at initial examination

WBC	5820 / µ1	TP	7.2 g/dl	LDH	174 U/l	Na	139 mmol/l	CEA	4.1 ng/ml
RBC	$442 imes 10^4$ / μ l	Alb	3.9 g/dl↓	BUN	26 mg/dl ↑	Κ	4.9 mmol/l	CA19-9	26.5 ng/ml
Hb	12.8 g/dl↓	AST	20 U/1	Crn	1.28 mg/dl ↑	Cl	102 mmol/l	SCC	1.6 ng/ml ↑
Ht	40.80 %	ALT	7 U/l	T.Cho	223 mg/dl	Ca	9.6 mg/dl	H. pylori-IgG	30 U/l †
Plt	37.7×10^4 / μ l	γ-GTP	24 U/l	UA	7.9 mg/dl ↑				

Arrows pointing up or down indicate a reduction or elevation of the parameter level, respectively. Alb, albumin; ALT, alanine aminotransferase; AST, aspartate aminotransferase; BUN, blood urea nitrogen; CA19-9, carbohydrateantigen 19-9; CEA, carcinoembryonic antigen; Crn, creatinine; γ -GTP, gamma-glutamyl transpeptidase; IgG, immunoglobulin G; Hb, hemoglobin; Ht, hematocrit; LDH, lactate dehydrogenase; Plt, platelets; RBC, red blood cell; SCC, squamous cell carcinoma antigen; T. Cho, total cholesterol; TP, total protein; UA, urinalysis; WBC, white blood cell

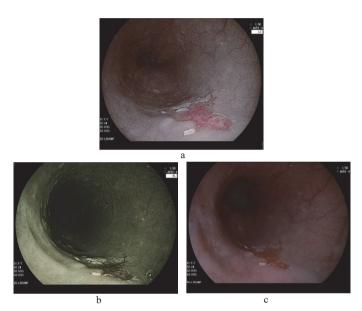

Fig. 1. Endoscopic images of esophageal cancer The images reveal a IIc lesion in the mid-esophagus. a: LCI, b: BLI, c: WLI

examination. These results revealed mild anemia, hypoalbuminemia, and a decreased renal function. One tumor marker (the SCC antigen) was mildly elevated and the serum anti-*Helicobacter pylori* (*H. pylori*) antibody result was positive (titer 30 U/ml).

[Upper gastrointestinal endoscopy] Prior LCI revealed a reddish, irregular, shallow depressed lesion (10 mm in diameter; IIc) in the midesophagus (Fig. 1a), which was displayed as a brownish area upon BLI (Fig. 1b) and was clearly demarcated from the non-tumor area upon WLI (Fig. 1c). SCC was detected in the same area, and the depressed surface was not markedly uneven, suggesting that the lesion was intramucosal. In addition, a highly deformed and irregular depressed lesion with fold convergence was discovered in the incisura of the lesser curvature (Fig. 2a). LCI also revealed a small IIc lesion in the lesser curvature of the antrum (Fig. 2a, yellow arrows). Biopsies of the two lesions revealed that they were welldifferentiated adenocarcinomas. The background gastric mucosa exhibited corporal atrophy with diffuse redness, suggestive of *H. pylori*-associated gastritis (Fig. 2b).

[Colonoscopy] Colonoscopy revealed a welldefined, rounded, ulcerative tumor (type 2) in the transverse colon (Fig. 3a), and a biopsy specimen revealed that it was a well-differentiated adenocarcinoma. In addition, multiple colorectal polyps were discovered at the same time (Fig. 3b).

[NBI magnified endoscopy and ESD for esophageal cancer] NBI magnified endoscopy was performed on the esophageal lesion, and its microvasculature was classified as type B1 according to the Esophageal Association classification¹²⁾ (Fig. 4a). ESD was performed on the esophageal lesion based on magnification endoscopic findings. Pathologically, the lesion was

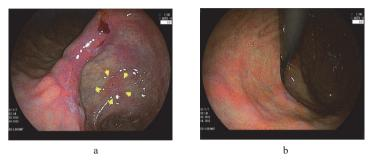

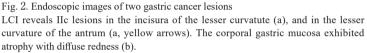

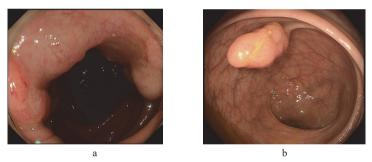

Fig. 3. Endoscopic images of colon cancer and rectal polyp Colonoscopy reveals a type 2 tumor in the transverse colon (a), and a rectal polyp (b).

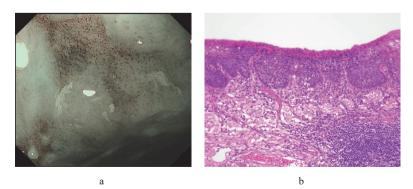

Fig. 4. NBI magnified endoscopy and a histological specimen for esophageal cancer The microvasculature of the esophageal lesion was classified as type B1 (a). Pathologically, the tumor cells were limited to the mucosa (b) (hematoxylin-eosin stain, 20×10 magnification).

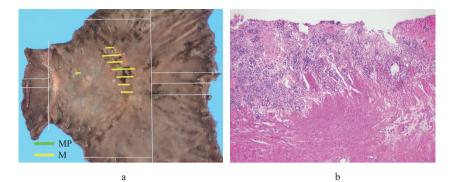

Fig. 5. The fixed and histological specimens of the resected gastric cancer The fixed specimen reveals the two cancers in the incisura and antrum (a). Pathologically, the main lesions were located in the mucosa, with some invasion into the muscle layer (b) (hematoxylin-eosin stain, 10×4 magnification).

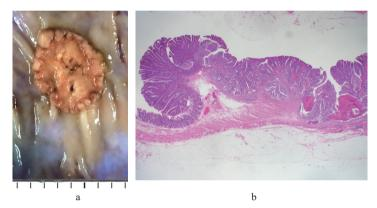

Fig. 6. The fixed and histological specimens of the resected transverse colon cancer The fixed specimen reveals a type 2 tumor (a). The cancer lesion invaded the muscle layer (b) (hematoxylin-eosin stain, 10×1.2 magnification).

 7×5 mm in size and classified as 0-IIc, and the tumor cells were limited to the mucosa (SCC, pTla-LPM, INFa, ly0, v0, pHM0 [3 mm], pVM0, pR0, pCurA) (Fig. 4b).

[Simultaneous surgical operation for multiple gastric cancers and colorectal cancer]

The preoperative clinical diagnoses of the two gastric cancers were (1) ML, Less, type 0-IIc, cT1bN0M0, and cStage IA, and (2) L, Less, type 0-IIc, cT1aN0M0, cStage IA; that of the colon cancer was type 2, cT2N0M0, cStage I. Thus, the patient was treated with surgery. Laparoscopyassisted distal gastrectomy with D1+ lymph-node dissection (Fig. 5a) and transverse colectomy with D2 lymph-node dissection (Fig. 6a) were performed for the gastric and colorectal lesions, respectively. The reconstruction methods were residual gastroduodenal anastomosis (Billroth I method) and colonic distal anastomosis, respectively. The main lesion in the stomach was a tumor arising from an ulcer scar, and was predominantly intramucosal with partial infiltration into the muscularis propria (MP) (Fig.5 a, b). In addition, the secondary lesion in the lesser curvature of the antrum was limited to the mucosa (M). The final pathological results for the main lesion were as follows: M; Less-Ant; size, 30×15 mm; 0-IIc; tub 1 > tub 2; pT2 (MP); UL1; Ly0; V0 (Victoria blue-hematoxylin and eosin staining [VB-HE]); PM0 (8 cm); DM0 (4 cm); pN0 (0/17); and pStage IB. Those for the secondary lesion were as follows: L; Less; size, 5×5 mm; 0-IIc; tub 1; pT1a (M); UL0; Ly0; V0 (VB-HE); and pStage IA. The resected specimen of the transverse colon revealed a rounded, raised lesion of approximately 30 mm in diameter, and the cancer had invaded the MP (Fig.6). The final pathological results were as follows: size, 32×27 mm; 2 (2/5 circ); tub 1 > tub 2; pT2 (MP); int; intermediate type (INFb); BD; grade 1; Ly0; V1a (VB-HE); Pn0; PM0 (40.5 cm); DM0 (10.5 cm); RM0; pN0 (0/8); and pStage I. This tumor was negative for RAS and BRAF p.V600E mutations.

DISCUSSION

We reported a case of synchronous MPMTs of the esophagus, stomach, and colon, detected by means of endoscopic screening. The esophageal cancer in most reports of triple cancer is advanced, requiring surgery. As esophageal cancer has a poor prognosis, its early detection is highly beneficial, as endoscopic treatment is still possible. The patient had a history of copious alcohol consumption and exhibited alcohol flushing syndrome; he also had a history of smoking and a family history of cancer. In patients with multiple cancer risk factors, it is important to consider the possibility of MPMTs.

Among the reported cases of triple cancer (esophageal, gastric, and colorectal cancers) in Japan, cases in which endoscopic treatment was performed for esophageal cancer are listed in Table 2. We searched the Igaku Chuo Zasshi (Japanese) database for records from 1995 to 2021. Including our case, six cases were selected^{13–17)}. The patient ages ranged from 55 to 74 years (mean age, 64 years); all six were men, and four of them had three early-stage cancers (cases 1, 2, 4, and 5). All patients are alive and have experienced no recurrence to date. Tumors were detected via screening or surveillance in 4 of 6 cases.

H. pylori infection is a major risk factor for gastric cancer¹⁸⁾. In this case, in addition to *H. pylori* infection, the patient's father had a history of gastric cancer. Factors that can lead to the development of multiple cancers include aging, alcohol consumption, smoking, and genetic factors. Heterozygous mutations in the *aldehyde dehydrogenase-2* (*ALDH2*) gene increases the risk of esophageal cancer^{19, 20)}. Lynch syndrome (hereditary non-polyposis colorectal cancer) increases the risk of developing colorectal, endometrial, ovarian, stomach, small intestine, hepatobiliary, renal pelvic, and ureteral cancer²¹⁾. This case, however, did not meet the Amsterdam criteria²²⁾ or criteria of the revised Bethesda guidelines²³⁾.

In this case, the simultaneous use of LCI and BLI may have contributed to the early detection of esophageal cancer. Fujifilm Corporation (Tokyo, Japan) has developed novel laser imaging systems

Table 2. Triple cancer of the esophagus, stomach, and colon - cases of endoscopic treatment for esophageal cancer

Case	First	Dublich		Age Gender	Synchronous/ metachronous	Esophageal cancer			Gastric cancer			Colon cancer			01		Method of
	First P author	year	Age			Macroscopic type	Depth	Treatment	Macroscopic type	Depth	Treatment	Macroscopic type	Depth	Treatment	–Observatio _t periods	¹ Prognosis	discovery
1	Bando	1997	74	Male	Synchronous	0-IIb	EP	EMR	0-IIa	М	EMR	0-IIb	М	Surgery	8 mo	Alive	Anemia
2	Murai	1998	64	Male	Synchronous	0-IIb	М	EMR	0-IIa	М	EMR	0-IIa+IIc	М	Surgery	24 mo	Alive	Surveillance
3	Nonaka	2001	55	Male	Metachronous	0-IIc	SM	ESD	0-IIc	М	Surgery	2	SS	Surgery	9 mo	Alive	Abdominal pain
4	Saeki	2006	60	Male	Synchronous	0-IIb	LPM	EMR	0-IIc, 0-IIc+IIa	SM, M	Surgery	0-IIa+IIc	М	EMR	31 mo	Alive	Stool occult
5	Miyazak	i 2009	64	Male	Synchronous	0-IIc	LPM	ESD	0-IIc+IIa	SM	Surgery	0-IIa+IIc	SM	Surgery	33 mo	Alive	Endoscopic screening
6	Our case	2022	67	Male	Synchronous	0-IIc	LPM	ESD	0-IIc	MP	Surgery	2	MP	Surgery	15 mo	Alive	Endoscopic screening

EMR, endoscopic mucosal resection; EP, epithelial; ESD, endoscopic submucosal dissection; LPM, lamina propria mucosa; M, mucosal; MP, muscularis propria; SM, submucosal

and multi-light technologies. A laser endoscopic system (LASEREO) with BLI was made available in Japan in 2011, and a system with LCI in 2014. In SCCs of the esophagus, BLI yields a high color contrast between lesions (displayed in brown) with intrapapillary capillary loops and the surrounding area, and it is useful in the early detection of esophageal cancers, visualized as brownish areas with vessels forming dot-like shapes, without magnification.

LCI provides sufficient light intensity, yielding bright images even in distant views, by using novel processing technology. LCI contributes to the improved diagnosis of various gastrointestinal tract lesions that are difficult to diagnose with WLI alone. Nakamura *et al.*⁸⁾ investigated the usefulness of LCI in detecting superficial esophageal SCCs compared with BLI-bright and WLI. They revealed that LCI improved the visibility of tumors compared with WLI, almost to the same extent as BLI-bright. In addition, Ono *et al.*¹¹⁾ discovered that LCI followed by WLI examination was more effective than WLI followed by LCI examination in detecting neoplastic lesions in the pharynx, esophagus, and stomach.

CONCLUSIONS

We reported a case of synchronous triple cancer of the esophagus, stomach, and colon, detected by means of gastrointestinal screening endoscopy. In patients with multiple cancer risk factors, it is important to consider the possibility of MPMTs, and upper gastrointestinal observation combined with IEE is useful in the early detection of lesions.

CONFLICTS OF INTEREST

The authors declare no conflict of interest associated with this manuscript.

REFERENCES

 Papaconstantinou D, Tsilimigras DI, Moris D, Michalinos A, Mastoraki A, Mpaili E, Hasemaki N, Bakopoulos A, Filippou D, Schizas D: Synchronous resection of esophageal cancer and other organ malignancies: A systematic review. World J Gastroenterol. 2019; 25: 3438-3449. doi: 10.3748/wjg.v25.i26.3438.

- Zhai C, Cai Y, Lou F, Liu Z, Xie J, Zhou X, Wang Z, Fang Y, Pan H, Han W: Multiple Primary Malignant Tumors - A Clinical Analysis of 15,321 Patients with Malignancies at a Single Center in China. J Cancer. 2018; 9: 2795-2801. doi: 10.7150/jca.25482.
- Zhan X, He L, Song K, Cao S, Meng E, Wang Y: Case Report: Triple Primary Malignant Tumors of the Esophagus, Stomach, and Colon in a Patient With Genetic Analysis. Front Genet. 2021; 12: 676497. doi: 10.3389/fgene.2021.676497.
- 4. Muto M, Minashi K, Yano T, et al.: Early detection of superficial squamous cell carcinoma in the head and neck region and esophagus by narrow band imaging: a multicenter randomized controlled trial. J Clin Oncol. 2010; 28: 1566-1572. doi: 10.1200/JCO.2009.25.4680.
- Tomie A, Dohi O, Yagi N, et al.: Blue Laser Imaging-Bright Improves Endoscopic Recognition of Superficial Esophageal Squamous Cell Carcinoma. Gastroenterol Res Pract. 2016; 2016: 6140854. doi: 10.1155/2016/6140854.
- Osawa H, Miura Y, Takezawa T, Ino Y, Khurelbaatar T, Sagara Y, Lefor AK, Yamamoto H: Linked Color Imaging and Blue Laser Imaging for Upper Gastrointestinal Screening. Clin Endosc. 2018; 51: 513-526. doi: 10.5946/ce.2018.132.
- Kitagawa Y, Suzuki T, Nankinzan R, Ishigaki A, Furukawa K, Sugita O, Hara T, Yamaguchi T: Comparison of endoscopic visibility and miss rate for early gastric cancers after Helicobacter pylori eradication with white-light imaging versus linked color imaging. Dig Endosc. 2020; 32: 769-777. doi: 10.1111/den.13585.
- Nakamura K, Urabe Y, Oka S, *et al.*: Usefulness of linked color imaging in the early detection of superficial esophageal squamous cell carcinomas. Esophagus. 2021; 18: 118-124. doi: 10.1007/s10388-020-00749-2.
- Yoshida N, Doyama H, Yano T, et al.: Early gastric cancer detection in high-risk patients: a multicentre randomised controlled trial on the effect of secondgeneration narrow band imaging. Gut. 2021; 70: 67-75. doi: 10.1136/gutjnl-2019-319631.
- Yamaoka M, Imaeda H, Miyaguchi K, Ashitani K, Tsuzuki Y, Ohgo H, Soma H, Hirooka N, Nakamoto

H: Detection of early stage gastric cancers in screening laser endoscopy using linked color imaging for patients with atrophic gastritis. J Gastroenterol Hepatol. 2021; 36: 1642-1648. doi: 10.1111/jgh.15312.

- Ono S, Kawada K, Dohi O, *et al.*: Linked Color Imaging Focused on Neoplasm Detection in the Upper Gastrointestinal Tract: A Randomized Trial. Ann Intern Med. 2021; 174: 18-24. doi: 10.7326/M19-2561.
- 12. Oyama T, Inoue H, Arima M, Momma K, Omori T, Ishihara R, Hirasawa D, Takeuchi M, Tomori A, Goda K: Prediction of the invasion depth of superficial squamous cell carcinoma based on microvessel morphology: magnifying endoscopic classification of the Japan Esophageal Society. Esophagus. 2017; 14: 105-112. doi: 10.1007/s10388-016-0527-7.
- Bando H, Yamamoto S, Kasajima H, Ietsugu K, Nakashima H, Kosugi M, Minouchi K, Yamamoto M, Annen Y: A case of synchronous triple mucosal cancer of the esophagus, stomach, and colon. Jpn J Cancer Clin. 1997; 43: 1485-1490 (Article in Japanese).
- Murai N, Murakami M, Aoki T, Ishihara A, Ohyama S, Niiya T, Katou T, Kusano M: A case of endoscopic treatment for synchronous early triple cancers occurring in the esophagus, stomach and colon. Prog Dig Endosc. 1999; 53: 162-163 (Article in Japanese). doi: 10.11641/ pdensks.53.0_162.
- Nonaka Y, Tsuge H, Yumura M: A case report of triple cancer of the esophagus, stomach, and rectum. J Jpn Surg Assoc. 2001; 62: 1564-1567 (Article in Japanese). doi: 10.3919/jjsa.62.1564.
- Saeki T, Shimizu R, Maeda Y: A case of synchronous triple early cancers of the esophagus, stomach and colon with curative resection. J Jpn Surg Assoc. 2006; 67: 488-493 (Article in Japanese). doi: 10.3919/jjsa.67.488.
- 17. Miyazaki S, Noda H, Fukuda N, Anami T, Morita T,

Akiyoshi T: A case of synchronous triple early cancers of the esophagus, stomach and colon discovered through medical examination. J Gastrointestinal Cancer Screen. 2009; 47: 463-469 (Article in Japanese).

- Uemura N, Okamoto S, Yamamoto S, Matsumura N, Yamaguchi S, Yamakido M, Taniyama K, Sasaki N, Schlemper RJ: Helicobacter pylori infection and the development of gastric cancer. N Engl J Med. 2001; 345: 784-789. doi: 10.1056/NEJMoa001999.
- Yokoyama A, Muramatsu T, Ohmori T, Higuchi S, Hayashida M, Ishii H: Esophageal cancer and aldehyde dehydrogenase-2 genotypes in Japanese males. Cancer Epidemiol Biomarkers Prev. 1996; 5: 99-102.
- 20. Yokoyama A, Ohmori T, Muramatsu T, Higuchi S, Yokoyama T, Matsushita S, Matsumoto M, Maruyama K, Hayashida M, Ishii H: Cancer screening of upper aerodigestive tract in Japanese alcoholics with reference to drinking and smoking habits and aldehyde dehydrogenase-2 genotype. Int J Cancer. 1996; 68: 313-6. doi: 10.1002/(SICI)1097-0215(19961104)68:3<313::AID-IJC8>3.0.CO;2-4.
- Vasen HF, Watson P, Mecklin JP, Lynch HT: New clinical criteria for hereditary nonpolyposis colorectal cancer (HNPCC, Lynch syndrome) proposed by the International Collaborative group on HNPCC. Gastroenterology. 1999; 116: 1453-1456. doi: 10.1016/ s0016-5085(99)70510-x.
- Vasen HF: Clinical diagnosis and management of hereditary colorectal cancer syndromes. J Clin Oncol. 2000; 18 (21 Suppl): 81S-92S.
- Umar A, Boland CR, Terdiman JP, et al.: Revised Bethesda Guidelines for hereditary nonpolyposis colorectal cancer (Lynch syndrome) and microsatellite instability. J Natl Cancer Inst. 2004; 96: 261-268. doi: 10.1093/jnci/djh0